Journal of Advanced Medical and Dental Sciences Research

@Society of Scientific Research and Studies NLM ID: 101716117

(p) ISSN Print: 2348-6805

Journal home page: www.jamdsr.com

doi: 10.21276/jamdsr

Index Copernicus value = 85.10

(e) ISSN Online: 2321-9599;

Original Research

Evaluation of postoperative pain following root canal treatment in nonvital pulp using hand and rotary instrumentation technique in known population

Dr. Ankita Handa, Dr. Shazia Mahreen, Dr. Piyush Kumar

MDS Conservative Dentistry and Endodontics

ABSTRACT:

Background: The present study was conducted to compare postoperative pain after root canal treatment using hand and rotary instruments in non- vital teeth. **Materials & Methods:** 50 patients requiring root canal treatment in non- vital molars were subjected to root canals treatment using the hand instrumentation in group I and ProTaper rotary instrumentation technique in group II. Postoperative pain was recorded using a visual analog scale (VAS) at 24 hours, 72 hours and 7 days. **Results:** VAS score 0 was seen in 21 at 24 hours, 23 at 72 hours and 25 at 7 days in group I and 23 at 24 hours, 25 at 72 hours and 25 at 7 days in group II. VAS score 1 was seen in 2 and score 2 in 2 patients in group I at 24 hours, in group II 1 patients each had score 1 and 2 at 24 hours. **Conclusion:** Authors found that rotary instrumentations had less postoperative pain as compared to hand instrumentation.

Key words: Pain, VAS, Root canal treatment.

Received: September 24, 2020 Revised: October 26, 2020 Accepted: October 28, 2020

Corresponding author: Dr Ankita Handa MDS Conservative Dentistry and Endodontist, Court Road Near Takiya Mazar Hazaribagh Jharkhand 825301

This article may be cited as: Handa A, Mahreen S, Kumar P. Evaluation of postoperative pain following root canal treatment in non- vital pulp using hand and rotary instrumentation technique in known population. J Adv Med Dent Scie Res 2020;8(12):102-104.

INTRODUCTION

Postoperative pain is a frequent complication associated with root canal treatment, and can be influenced by insufficient root canal preparation, extrusion of irrigant, debris or intra canal interappointment medicament, presence of preoperative pain, presence of periapical pathosis, and apical patency during root canal instrumentation. The apical extrusion of irrigant and debris, including bacteria and necrotic tissue, may lead to postoperative pain, inflammation and Even though all instrumentation techniques and instruments are associated with debris extrusion, may affect the amount of debris extrusion, the instrumentation technique and file design may affect amount of debris extrusion.

During chemomechanical preparation of the root canals, all instrumentation techniques can produce apical extrusion of debris, even when short of the apical foramen. Some debris, such as dentin and necrotic debris, microorganisms, pulp tissue remnants, and irrigating solutions cause irritation to the

periradicular tissue, thereby provoking different levels of postoperative pain.

Post-endodontic pain can be caused by several factors. The most important seems to be related to the instrumentation procedure, which can provoke an acute periapical inflammatory response secondary to mechanical, chemical and/or microbial injury to the periradicular tissues. Inflammation may be produced by the extrusion of dentinal debris, pulp tissue, microorganisms, and irrigants to the periapical tissues during chemo-mechanical preparation. The intensity of pain seems to be correlated with the extent of tissue simplify damage. In order to endodontic instrumentation and improve the fracture resistance of rotary nickel-titanium (NiTi) files, the concept of shaping canals with a single file was introduced in endodontics. The present study was conducted to compare postoperative pain after root canal treatment using hand and rotary instruments in non-vital teeth.

MATERIALS & METHODS

The present study was conducted in the department of Endodontics. It comprised of 50 patients requiring root canal treatment in non- vital molars. The study was approved from institutional ethical committee. All were informed and their consent waw obtained.

Data such as name, age, gender etc. was recorded. Mechanical preparation of the root canals was performed using the hand instrumentation using K file in group I and ProTaper rotary instrumentation technique in group II. Postoperative pain was recorded using a visual analog scale (VAS) at 24 hours, 72 hours and 7 days after the endodontic procedure. The assessment of postoperative pain was recorded as no pain, mild pain, moderate pain, and severe pain or flare-up. Results were tabulated and subjected to statistical analysis. P value less than 0.05 was considered significant.

RESULTS

Table I Distribution of patients

Groups	Group I	Group II	
Technique	Hand instrumentation	Rotary instrumentation	
Number	25	25	

Table I shows that hand instrumentation was performed in group I and ProTaper rotary instrumentation technique in group II. Each group comprised of 25 patients.

Table II Assessment of pain in both groups

VAS	Group I			Group II		
	24 hours	72 hours	7 days	24 hours	72 hours	7 days
0	21	23	25	23	25	25
1	2	2	0	1	0	0
2	2	0	0	1	0	0
3	0	0	0	0	0	0

Table II, graph I shows that VAS score 0 was seen in 21 at 24 hours, 23 at 72 hours and 25 at 7 days in group I and 23 at 24 hours, 25 at 72 hours and 25 at 7 days in group II. VAS score 1 was seen in 2 and score 2 in 2 patients in group I at 24 hours, in group II 1 patients each had score 1 and 2 at 24 hours. The difference was significant (P< 0.05).

Graph I Assessment of pain in both groups

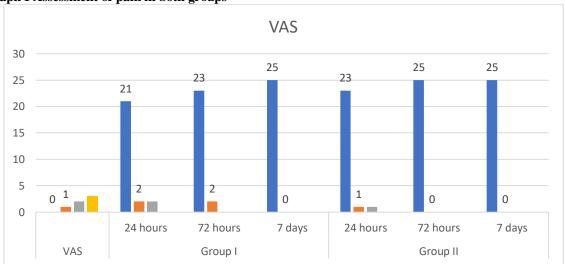

DISCUSSION

Postoperative pain, described as the perception of any annoyance after root canal treatment, is reported by 25-40% of patients, regardless of their pulp and peri-radicular status. Post-endodontic pain usually occurs during the first 2 days after treatment, and generally diminishes after a few hours. However, it sometimes persists for several days. According to a recent systematic review, the prevalence of pain during the first 24 hours after root canal treatment is 40%, falling to 11% after 7 days. Thus, pain control, both during and after root canal treatment, poses a huge challenge to the clinician.

The present study was conducted to compare postoperative pain after root canal treatment using hand and rotary instruments in non- vital teeth.

In this study we enrolled 50 patients with non- vital mandibular molars requiring root canal treatment. Relvas et al assessed postoperative pain in a prospective randomized clinical trial comparing two groups, using the Reciproc® system in one group and the ProTaper® rotary system in the other. The study included 78 male patients, aged 18-64 years (mean age of 26 years), with asymptomatic pulp necrosis in mandibular molar teeth (n = 78). The single-session endodontic treatment was performed by a single operator specialized in Endodontics. Mechanical preparation of the root canals was performed using the ProTaper® and Reciproc® instrumentation techniques. Postoperative pain was recorded using a verbal rating scale (VRS) and verbal description with well-defined categories at the three following time intervals: 24 h, 72 h, and 7 days after the endodontic procedure. The assessment of postoperative pain was recorded as no pain, mild pain, moderate pain, and severe pain or flare-up. The incidence of postoperative pain in the ProTaper group (PT) 24 h after the endodontic procedure was 17.9 and 5.1 % after 72 h. In the Reciproc group (RP), the incidence after 24 h was 15.3 and 2.5 % after 72 h. No patients presented severe pain at the time intervals assessed. No significant difference (p> 0.05) in postoperative pain was found between the ProTaper® and Reciproc® instrumentation technique during endodontic treatment in this study.

We found that VAS score 0 was seen in 21 at 24 hours, 23 at 72 hours and 25 at 7 days in group I and 23 at 24 hours, 25 at 72 hours and 25 at 7 days in group II. VAS score 1 was seen in 2 and score 2 in 2 patients in group I at 24 hours, in group II 1 patients each had score 1 and 2 at 24 hours. al compared clinically the incidence of postoperative pain after endodontic treatment using the Reciproc System, taking into account the operator's experience. One hundred patients scheduled for routine endodontic treatment were enrolled in this study. Endodontic treatment was carried out in a single visit by undergraduate and postgraduate students. The chemomechanical preparation of root canals was performed with Reciproc instruments. Pre-treatment and postoperative pain was recorded using a visual analogue scale (VAS). Postoperative pain and the need for analgesic consumption were assessed at 4, 8, 16, 24, 48 and 72 hours post-treatment. The mean value of pain after root canal treatment was 1.13±1.94 and 1.91±2.07 on a VAS between 0 and 10 in treatments performed by undergraduate

postgraduate students, respectively. There was a significant difference in the incidence of postoperative pain between the two groups (P<0.05).

The shortcoming of the study is small sample size.

CONCLUSION

Authors found that rotary instrumentations had less postoperative pain as compared to hand instrumentation.

REFERENCES

- Bashetty K, Hegde J. Comparison of 2% chlorhexidine and 5.25% sodium hypochlorite irrigating solutions on postoperative pain: a randomized clinical trial. Indian J Dent Res 2010; 21:523–527.
- 2. Elmubarak AH, Abu-Bakr NH, Ibrahim YE et al. Postoperative pain in multiple-visit and single-visit root canal treatment. J Endod 36:36–9.
- 3. Nekoofar MH, Sheykhrezae MS, Meraji N et al. Comparison of the effect of root canal preparation by using Waveone and Protaper on postoperative pain: a randomized clinical trial. J Endod 2015;41:575–578.
- 4. Pasqualini D, Mollo L, Scotti N et al. Postoperative pain after manual and mechanicalglide path: a randomized clinical trial. J Endod 2012;38:32–6.
- Alves VO. Endodontic flare-ups: a prospective study. Oral Surg Oral Med Oral Pathol Oral Radiol Endod 2010; 110:68–72.
- Masoud P, Jalali S, Haghdoost AA et al. Comparison of the effect of various irrigants on apically extruded debris after root canal preparation. J Endod 2012; 38:21–27.
- 7. Sathorn C, Parashos P, Messer H. The prevalence of postoperative pain and flare-up in single and multiple visit endodontic treatment: a systematic review. Int Endod J 2008;41:91–9.
- Tanalp J, Kaptan F, Sert S et al. Quantitative evaluation of the amount of apically extruded debris using 3 different rotary instrumentation systems. Oral Surg Oral Med Oral Pathol Oral Radiol Endod 2006;101:250–257.
- 9. Burklein S, Benten S, Schafer E. Quantitative evaluation of apically extruded debris with different single file systems: Reciproc, F360 and OneShape versus Mtwo. Int Endod J 2013;47:405–9.
- 10. De-Deus G, Neves A, Silva EJ et al. Apically extruded dentin debris by reciprocating single file and multi file rotary system. Clin Oral Investig 2014;19:357–61.
- 11. Relvas JB, Bastos MM, Marques AA, Garrido AD, Sponchiado EC. Assessment of postoperative pain after reciprocating or rotary NiTi instrumentation of root canals: a randomized, controlled clinical trial. Clinical oral investigations. 2016 Nov 1;20(8):1987-93.
- 12. García-Font M, Duran-Sindreu F, Calvo C, Basilio J, Abella F, Ali A, Roig M, Olivieri JG. Comparison of postoperative pain after root canal treatment using reciprocating instruments based on operator's experience: A prospective clinical study. Journal of clinical and experimental dentistry. 2017 Jul;9(7):869.